

Concordance of Cytomorphological Features of Cervical Lymphadenitis Suspected for Mycobacterium Tuberculosis on Fine Needle Aspiration Biopsy with GeneXpert for Mycobacterium Tuberculosis on Aspirated Material

Hamza Mansur^{1*}, Muhammad Asif¹, Muhammad Tahir Khadim², Iqbal Muhammad Khan³, Rabia Ahmed¹, Anza Azhar⁴ and Madeeha Anwar¹

¹Department of Histopathology and Cytopathology, Armed Forces Institute of Pathology, Rawalpindi, Pakistan

²Commandant Armed Forces Institute of Pathology, Rawalpindi, Pakistan

³Department of Histopathology and Cytopathology, Rehman Medical Institute, Peshawar, Pakistan

⁴Department of Prosthodontics, Armed Forces Institute of Dentistry, Rawalpindi, Pakistan

*Corresponding author: Hamza Mansur, Department of Histopathology and Cytopathology, Armed Forces Institute of Pathology, Rawalpindi, Pakistan, Tel: +92-321-5328879; E-mail: hamza2407@gmail.com

Received date: November 25, 2018; Accepted date: December 05, 2018; Published date: December 11, 2018

Copyright: © 2018 Mansur H, et al. This is an open-access article distributed under the terms of the Creative Commons Attribution License, which permits unrestricted use, distribution, and reproduction in any medium, provided the original author and source are credited.

Abstract

Objective: The objective of the study was to correlate different cytomorphological presentations of cervical lymphadenitis suspected for Mycobacterium Tuberculosis (MTB) on Fine Needle Aspiration Cytology (FNAC) with MTB detection by geneXpert on aspirated material.

Study Design: Comparative, cross sectional study.

Place and Duration of Study: Department of Histopathology, Armed Forces Institute of Pathology (AFIP), Rawalpindi, Pakistan, from January 2017 through November 2018.

Methodology: Fine needle aspirates of total 100 patients with cervical lymphadenitis suspected for MTB were included in the study and the cytology was compared with geneXpert, keeping geneXpert as gold standard. After obtaining FNA aspirates from cervical lymph nodes, the smears were evaluated for various patterns of granulomatous inflammation. The aspirate was sent to the microbiology department for confirmation of presence of MTB by PCR (geneXpert), results of which were then compared. Data was analyzed using SPSS version 23. Descriptive statistics, frequencies and percentages were calculated.

Results: A total of 100 samples of cervical lymphadenitis, in which MTB was suspected, were evaluated out of which 53 were males and 47 were females. The male to female ratio was 1.12:1. Mean age of population in study was 31 ± 15 years. Minimum age at presentation was 4 years and maximum age was 72 years. Maximum incidence of disease was seen in young patients between 15 and 40 years. On FNAC smears, a total of 61% (n=61) cases showed granulomas with caseous necrosis, 14% (n=14) cases showed abscess only, 10% cases (n=10) showed granulomas only, 10% (n=10) cases showed granulomas with abscess while 5% (n=5) cases showed caseous necrosis only. A total of 78 cases were positive for MTB while 22 cases were negative when compared with molecular analysis on aspirated material. Positivity for MTB by geneXpert was seen in 93% (n=57) cases with both caseous necrosis and granulomas, 80% (n=4) cases with caseous necrosis only, 80% (n=10) cases having granulomas along with neutrophilic abscess, 70% (n=7) cases showing only granulomas and 14% (n=2) cases with neutrophilic abscess only (p value<0.05). The sensitivity of FNAC was 97% and specificity was 54%. Positive predictive value (PPV) was 88% and Negative predictive value (NPV) was 85%.

Conclusion: MTB was detected by GeneXpert in a significant percentage of the FNAC samples included in our study. FNAC is a rapid, safe, inexpensive, easily available, minimally invasive, outpatient procedure and GeneXpert can be performed on the aspirated material for the diagnosis of cervical lymphadenitis suspected for MTB infection. This can aid the clinicians in timely initiation of Anti Tuberculous Treatment (ATT) in our country where tuberculosis is rampant and advanced diagnostic facilities are not easily accessible.

Keywords: Cervical lymphadenitis; Cytopathological patterns; Fine needle aspiration; GeneXpert

Introduction

Mycobacterium Tuberculosis (MTB) is a major health problem in developing countries including Pakistan [1]. According to World Health Organization estimate, approximately a third of world's population remains infected with MTB with an incidence of 9 million

cases per year [2]. Most of the cases of MTB (81%) account for in twenty-two high burden countries of the world [3]. The major reasons for this high MTB burden are scarce diagnostic and insufficient treatment facilities [3]. Asia (58%) and Africa (27%) share the major MTB burden with approximately 8.6 million new MTB cases reported during the year 2012 [3]. The problem is further compounded by emergence of multi drug resistant (MDR) and extremely drug resistant (XDR) strains of MTB, which not only poses a treatment dilemma but also hampering the MTB control measures in these developing countries [4]. Worldwide, 450,000 new cases of MDR TB were estimated in 2012 with high mortality rates; 9.6% of MDR strains were XDR [3]. MTB is currently said to be the leading cause of death among the curable infectious diseases [5].

Currently, Pakistan is at fifth position among the twenty two countries carrying a high burden of MTB in the world [3]. According to WHO survey, the incidence of MTB cases in Pakistan in 2012 was 231/100,000 population with a prevalence of 376/100,000 population [3]. Unfortunately, majority of MTB cases remain undiagnosed due to poverty, lack of disease awareness, inappropriate diagnostic facilities which further adds to MTB burden in Pakistan [6]. Therefore, a combined approach is required for accurate and timely diagnosis of MTB using precise clinical judgment supported well by diagnostic facilities [6].

Extrapulmonary tuberculosis (EPTB) is an important manifestation of MTB which remains undiagnosed due to diagnostic challenges in developing countries. EPTB can involve any organ of the body including appendix, small and large intestine, skin, soft tissues, genitourinary tract and brain, and most frequently, it manifests as peripheral lymphadenopathy [7]. The prevalence of EPTB is not known yet but local studies done in Pakistan report its frequency to be 25.2% and 33% respectively [8,9]. The frequency of EPTB is on a rise in developing countries due to co-infection with Human Immunodeficiency virus (HIV) [10]. In a study carried out in Pakistan, the frequency of EPTB was found to be 58% with lymph nodes as major extra pulmonary organ involved [11]. WHO recommends the use of molecular techniques for detection of extrapulmonary tuberculosis instead of conventional microscopy smear for AFB [3].

Isolation of the organism in EPTB by culture remains a gold standard, but it requires specialized facility of Biosafety level 3 which is not available widely and takes a lot of time which may delay commencement of ATT [12]. The most commonly used techniques include direct demonstration of organisms by Ziehl Nielsen (ZN) smears which can also be used for monitoring the treatment but it lacks specificity and sensitivity due to sparse number of MTB bacilli in FNAC aspirates [12]. Detection of Mycobacterial deoxyribonucleic acid (DNA) using polymerase chain reaction (PCR) is very accurate but expensive which can be another challenge in poor resource settings. It can be readily performed on the aspirated samples for detection of MTB and ruling out other cytomorphological mimics. FNA cytology has recently overtaken other diagnostic modalities in diagnosing EPTB as it is rapid, safe and minimally invasive tool for evaluating peripheral lymphadenopathy.

The objective of the study is to correlate different cytomorphological presentations of cervical lymphadenitis suspected for MTB on FNAC with MTB detection by geneXpert on aspirated material.

Material and Methods

This comparative, cross-sectional study was carried out in the Department of Histopathology in collaboration with the Department of Microbiology, Armed Forces Institute of Pathology (AFIP), Rawalpindi and National Institute of Health, Islamabad from January 2017 to November 2018 after taking approval of Institutional Review Board and Institutional Ethical Committee, AFIP Rawalpindi.

A total of 100 patients were included in the study using non-probability, consecutive sampling. Written informed consent was taken from the patients with the permission to publish the study later in any journal. Consent of parent/guardian was taken in patients less than 18 years of age.

Patients of both genders and all ages having clinical suspicion of tuberculosis presenting with cervical lymphadenopathy were included in the study. While, patients declining to give informed consent, previously diagnosed cases of MTB, patients on ATT, patients suspected to have cervical lymphadenopathy other than MTB (reactive lymphoid hyperplasia/ lymphoma/ metastatic carcinoma), acellular smears and cases with discrepancy in cytological opinion were excluded from the study.

FNA was performed by on cervical lymph nodes and material was aspirated. The smears were prepared, fixed by air drying and immersion in 95% ethyl alcohol. The smears were stained with Diff quick, Hematoxylin and Eosin, Papanicolaou stains for cytological analysis. Fine cytological details like epithelioid cell granulomata, Langhan's type giant cells, caseous necrosis and abscess (alone or in combination), were noted.

Simultaneously, sample from the aspirate was sent in normal saline for microbiological analysis keeping geneXpert as gold standard for diagnosis. The results were interpreted by the GeneXpert system from measured fluorescent signals and embedded calculation algorithms. Results were displayed on the results window. Lower Cycle threshold (Ct) values represent a higher starting concentration of DNA template; higher Ct values represent a lower concentration of DNA template. Where MTB target DNA is detected - the MTB result were displayed at High, Medium, Low or Very Low depending on the Ct value of the MTB target present in the sample.

High standards of biosafety measures were adopted during the procedure. It was ensured that aseptic procedures were employed during sample collection. To avoid cross contamination, personal protective clothing and sterile equipment was used. Sample processing was done in microbiology and cytology laboratory under the supervision of a qualified pathologist. All procedures were performed according to cytopathology and microbiology laboratory biosafety guidelines, standard operating procedures (SOPs) and biohazard waste disposal.

Quality assurance was ensured during the whole procedure. The FNAC slides were interpreted and reviewed by two pathologists to remove bias. Cases having discrepancy in opinion were not included further in the study to ensure uniformity. GeneXpert samples were processed as per SOPs, no expired reagent was used and samples were kept at the required temperature. Positive and negative controls were applied with each batch. Aspirates from lymph nodes showing reactive lymphoid hyperplasia with background polymorphous population of lymphoid cells was taken as negative control.

The data was analyzed using Statistical Package for Social Sciences (SPSS) version 23.0 (BM Corp., Armonk, NY, USA). Mean and SD was

calculated for quantitative variables. Frequencies and percentages were calculated for qualitative variables. Associations were calculated as p-value.

Results

A total of 100 samples evaluated for cervical lymphadenitis out of which 53 were males and 47 were females. The male to female ratio was 1.12:1. Hence, no significant gender association was seen in our study (Table 1) (p value<0.8). Mean age of population in study was 31 ± 15 years with a range of 68 years. Minimum age at presentation was 4 years and maximum age was 72 years. Maximum incidence of disease was seen in young patients between 15 and 40 years. On FNAC smears, a total of 61% (n=61) cases showed granulomas with caseous necrosis, 14% (n=14) cases showed neutrophilic abscess only, 10% cases (n=10) showed granulomas only, 10% (n=10) cases showed granulomas with neutrophilic abscess while 5% (n=5) cases showed caseous necrosis only. A total of 78% (n=78) cases out of 100 were positive for MTB by geneXpert on aspirated material, while 22% cases (n=22) were negative. Smears showing granulomas along with caseous necrosis were 93% (n=57) positive for MTB by geneXpert while 7% (n=4) cases were negative. Smears showing caseous necrosis only had 80% (n=4) cases positive for MTB by geneXpert while 20% (n=1) were negative. Smears having granulomas with neutrophilic abscess had 80% (n=8) cases positive for MTB by geneXpert and 20% cases (n=2) were negative, smears showing only granulomas were 70% (n=7) positive for MTB by geneXpert while 30% (n=3) were negative. However, smears showing only neutrophilic abscess had 14% (n=2) cases positive by geneXpert for MTB while 86% (n=12) were negative (Table 2) (p value <0.05). The sensitivity of FNAC was 97% and specificity was 54. PPV was 88% and NPV was 85% (Figures 1 and 2).

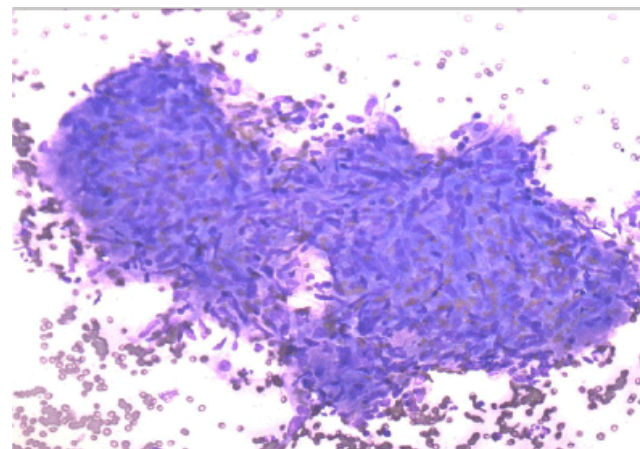

Figure 2: Collection of epithelioid cell granuloma (Diff quick).

S. No	Gender	Positive	Negative	P value
1	Male	37	16	0.8
2	Female	35	12	

Table 1: Gender distribution.

S. No	Cytomorphological Pattern	Cases	GeneXpert		P value
			Positive	Negative	
1	Granulomas	10	7	3	<0.05
2	Caseous necrosis	5	4	1	
3	Abscess	14	2	12	
4	Granuloma with caseous necrosis	61	57	4	
5	Granuloma with abscess	10	8	2	
Total		100	78	22	

Table 2: Cytomorphological parameters with GeneXpert results.

Discussion

Tuberculosis is a chronic granulomatous disease caused by MTB involving lungs and extra pulmonary sites; of which lymph node is the most common [7]. In spite of good progress made in treatment and prophylaxis, it still is a major global health problem [13,14]. Most important cytomorphological features of Extra Pulmonary Tuberculosis (EPTB) lymphadenitis include epithelioid cell granulomas, Langhan's type giant cells, caseation necrosis while few cases show superadded neutrophilic abscess as well. However, gold standard for diagnosis remain microbiological culture techniques which is time consuming and molecular analysis which is not widely available [3,15].

In our study mean age of our patients was 31 ± 15 years with a wide range of 68 years. Most of the patients belonged to low and middle socioeconomic class. Maximum prevalence of disease was seen in

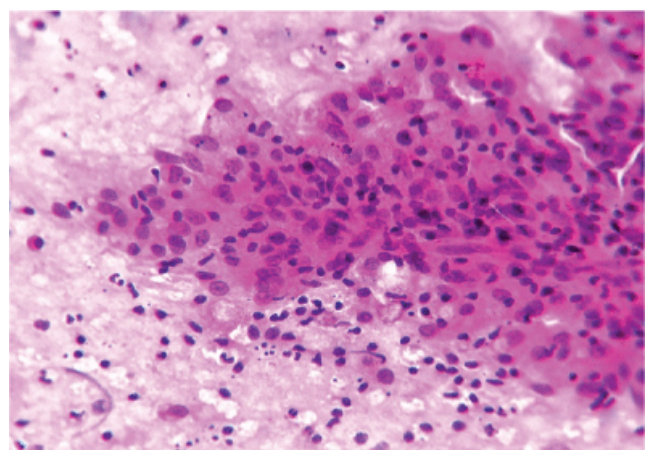

Figure 1: Epithelioid cell granuloma with background caseous necrosis (H&E).

young patients in second, third and fourth decades of life. Our findings were in lines with a local study which showed mean age at diagnosis at 30 years with a range of 2-75 years with maximum incidence of disease in the fourth decade [6]. A similar study in India showed mean age at diagnosis 29 ± 14 years and maximum number of cases were from third decade [14].

No gender predilection was seen in our study with 53 subjects being males and 47 being females. Hence, no significant association was observed between gender and EPTB of cervical lymph nodes. Similarly, no gender association was seen in a local study conducted by Ikram A et al in Pakistan [6]. However, a number of studies from the United States, Nepal, Germany and India have reported that females were more likely to develop EPTB [16]. A recent study in Africa showed female majority with male to female ratio of 0.75:1 [17]. Likewise, a study in India showed female predominance in EPTB of lymph nodes [18]. Another study in Pakistan conducted by Majeed et al also showed female preponderance with 68% of cases being females [7].

In our study, the predominant cytomorphological pattern was granulomas with caseating necrosis (61%) followed by abscess (14%) and granulomas without necrosis (10%) respectively which is consistent with literature data available based on studies done previously. An African study also showed granuloma with caseous necrosis as predominant cytomorphological pattern (68%) followed by granulomas only (22%) [17]. Similarly a study conducted in India demonstrated granuloma with caseous necrosis as predominant pattern (49%) followed by caseous necrosis (31%) [19]. In a separate study, about two third cases were showing granulomas with caseous necrosis and approximately one third of the cases showed either granuloma or caseous necrosis [20]. Another study demonstrated caseous necrosis with granulomas as predominant cytomorphological finding (43%) followed by caseous necrosis only (32%) and granulomas only (25%) [16].

Microbiological confirmation for MTB was done in all aspirates and 93% (n=57) of smears showing granulomas along with caseous necrosis were positive for MTB. A total of 70% (n=7) smears having only granulomas were positive for MTB while cases showing only abscess had low yield for MTB; 14% (n=2). A similar regional study also concluded cases with caseous necrosis with granulomas were 88% positive for MTB, cases with only granuloma were 83% positive and cases with necrosis alone were 84% positive when compared with microbiological results [18]. A study in Pakistan by Majeed, et al. showed significant association between caseous necrosis and AFB detection by microbiological techniques (93%) [7]. These all findings are in agreement with the results of our study.

However, a recent study done in India showed discordant results. It concluded that caseous necrosis with granulomas on FNAC had limited value (53%) in predicting MTB lymphadenitis when compared with microbiological results whereas caseous necrosis had greater diagnostic role when tuberculous lymphadenitis is suspected with 78% positive results [19].

Sensitivity of FNAC in our study was 97% while specificity was 54%. A study conducted on fine needle aspirates of lymph nodes suspicious for MTB found similar results and described sensitivity and specificity of FNA showing classical cytomorphology for MTB to be around 97% and 100% respectively when compared with microbiological analysis [17,21]. An Indian study on pediatric Tuberculous lymphadenitis reported sensitivity and specificity of 98 % and 100% respectively [22].

The advent of molecular techniques in last few decades has vastly improved diagnostic accuracy of infectious communicable diseases like MTB. However, these techniques are expensive and not widely available in our country where excellent diagnostic health care facilities are limited to tertiary care centers only. Our study advocates that FNAC is a reliable diagnostic tool for tuberculous lymphadenitis. Its usefulness has been widely reported by many authors as well [23,24]. Parameters such as caseation necrosis with granulomas show high association with MTB lymphadenitis. However, aspirates showing only abscess or granulomas alone may be evaluated accordingly for other causes like acute bacterial lymphadenitis, sarcoidosis or fungal infection based on clinical suspicion.

Conclusion

FNAC is a rapid, safe, inexpensive, easily available, minimally invasive and an outpatient procedure for the diagnosis of cervical lymphadenitis suspected for MTB. The results of FNAC are available within few days which can aid clinician in timely initiation of Anti Tuberculous Treatment in country like ours where advanced diagnostic facilities are not easily accessible. Where ever possible, a multidisciplinary diagnostic approach involving clinical suspicion, radiological findings, histopathology and microbiological analysis must be adopted for best possible results and patient management.

References

1. World Health Organization. Tuberculosis Fact sheet.
2. World Health Organization. Global Tuberculosis report 2015, pp: 5-6.
3. World Health Organization. Global tuberculosis control: WHO Report 2013, Geneva, Switzerland.
4. Tanveer M, Hassan Z, Siddique AR, Ali A, Kanji A, et al. (2008) Genotyping and drug resistance patterns of *M. tuberculosis* strains in Pakistan. *BMC Infect Dis* 8:171.
5. World Health Organization. Global Tuberculosis 2014 report, 1-2.
6. Ikram A, Ahmed A, Khan FA, Khadim MT, Satti L (2015) Rapid Mycobacterium tuberculosis DNA detection on fine needle aspirates from extra pulmonary lymph nodes. *J Coll Physician Surg Pak* 25: 417-421.
7. Majeed MM, Bukhari MH (2011) Evaluation for granulomatous inflammation on fine needle aspiration cytology using special stains. *Path research Int*, pp: 1-8.
8. Butt T, Kazmi SY, Ahmad RN, Mahmood A, Karamat KA, et al. (2003) Frequency and antibiotic susceptibility pattern of Mycobacterial isolates from extra-pulmonary tuberculosis cases. *J Pak Med Assoc*, pp: 328-332.
9. Ahmed M, Aziz S (1998) Pattern of tuberculosis in general practice. *J Pak Med Assoc* 48:183-184.
10. Damor P, Thakor N, Baranda U, Gadhavi R, Patel N, et al. (2015) Human immunodeficiency virus associated tuberculous lymphadenitis: a clinical study of 50 cases of Saurashtra region of Gujarat, India. *Int J Advances in Med* 2: 100-103.
11. Javaid A, Hasan R, Zafar A, Ghafoor A, Pathan AJ, et al. (2008) Prevalence of primary multidrug resistance to antituberculosis drugs in Pakistan. *Int J Tuberc Lung Dis* 12: 326-331.
12. Annam V, Karigoudar MH, Yelikar BR (2009) Improved microscopical detection of acid-fast bacilli by the modified bleach method in lymphnode aspirates. *Indian J Pathol Microbiol* 52: 349-352.
13. Bayazt YA, Bayazt N, Namiduru M (2004) Mycobacterial Cervical Lymphadenitis. *ORL* 66: 275-280.
14. Rana S, Farooqui MR, Rana S, Anees A, Ahmad Z, et al. (2015) The role of laboratory investigations in evaluating abdominal tuberculosis. *J Fam Community Med* 22: 152-157.

15. Biadglegne F, Tesfaye W, Sack U, Rodloff AC (2013) Tuberculous lymphadenitis in northern Ethiopia: in a public health and microbiological perspectives. *PLoS One* 8: e81918.
16. Narang S, Solanki A, Kashyap S, Rani L (2015) Utility of fine needle aspiration cytology to comprehend the pathogenesis of extrapulmonary tuberculosis. *Diagn Cytopathol* 44: 98-102.
17. Rammeh S, Romdhane E, Toumi A, Houcine Y, Lahiani R, et al. (2018) Efficacy of fine-needle aspiration cytology in the diagnosis of tuberculous cervical lymphadenitis. *Acta Cytologica* 62: 99-103.
18. Mittal P, Handa U, Mohan H, Gupta V (2010) Comparative evaluation of fine needle aspiration cytology, culture, and PCR in diagnosis of tuberculous lymphadenitis. *Diagn Cytopathol* 39: 822-826.
19. Khajuria R, Singh K (2016) Cytomorphological features of tuberculous lymphadenitis on FNAC. *JK Science* 18: 63-66.
20. Abdissa K, Tadesse M, Bezabih M, Bekele A, Apers L, et al. (2014) Bacteriological methods as add on tests to fine-needle aspiration cytology in diagnosis of tuberculous lymphadenitis: can they reduce the diagnostic dilemma? *BMC Infect Dis* 14: 720.
21. Mistry Y, Ninama GL, Mistry K, Rajat R, Parma R, et al. (2012) Efficacy of fine needle aspiration cytology, Ziehl-Neelsen stain and culture (BACTEC) in diagnosis of tuberculosis lymphadenitis. *Natl J Med Res* 2: 77-80.
22. Bhaskar M, Dhinesh BK (2015) A comparative study of diagnostic efficacy of fine needle aspiration cytology of cervical and axillary lymphadenopathy as compared to open biopsy for histopathological examination in Karpaga Vinayaga Medical College and Hospital, Madhuranthagam. *J Dent Med Sci* 14: 57-62.
23. Gunvanti BR, Sangita R, Pragnesh P, Ashish P (2014) Diagnostic efficacy of fine needle aspiration cytology in cervical lymphadenopathy - a one year study. *Int J Med Pharm Sci* 4: 1-8.
24. Balaji J, Sundaram SS, Rathinam SN, Rajeshwari PA, Vasantha ML (2009) Fine needle aspiration cytology in childhood TB lymphadenitis. *Ind J Pediatr* 76: 1241-1246.