Migration of mercury from dental amalgam through human teeth

Hugh H. Harris, Stefan Vogt, Harold Eastgate, Daniel G. Legnini, Benjamin Hornberger, Zhonghou Cai, Barry Lai and Peter A. Lay.

**Supplementary Data** 

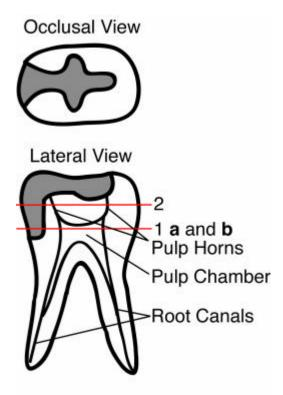

## Figure S1

**Figure S1.** Schematic of the class two mesio-occlusal filling originally present in all teeth examined. The amalgam filling is shown in grey. The sectioning locations for the images shown in Figs. 1a and b and Fig. 2 (different teeth for each section) are indicated with red lines.