RESEARCH ARTICLE

Protective Effects of Chrysin in Rats with Ovarian Torsion

Deniz DİRİK ^{1,a (*)} Ahmet Ufuk KÖMÜROĞLU ^{2,b} Volkan KOŞAL ^{3,c} Yıldıray BAŞBUĞAN ^{4,d} Uğur ÖZDEK ^{2,e} Pınar KOLUSARI ^{5,f} Ömer Faruk KELEŞ ^{6,g}

¹Van Yuzuncu Yil University, Faculty of Medical, Obstetrics and Gynecology Department, TR-65080 Van - TURKEY ² Van Yuzuncu Yil University, Health Service Vocational School of Higher Education, TR-65080 Van - TURKEY

³ Van Yuzuncu Yil University, Faculty of Veterinary, Department of Artificial Insemination, TR-65080 Van - TURKEY

⁴ Van Yuzuncu Yil University, Faculty of Veterinary, Internal Medicine, TR-65080 Van - TURKEY

⁵ Van Educational and Research Hospital, Department of Anesthesiology and Reanimation, TR-65080 Van - TURKEY

⁶ Van Yuzuncu Yil University, Faculty of Veterinary, Department of Pathology, TR-65080 Van - TURKEY

ORCIDs: * 0000-0002-5169-4052; * 0000-0002-0371-9251; * 0000-0001-4268-5046; * 0000-0001-5124-7853; * 0000-0002-0709-1545 f 0000-0002-3081-9960; ^g 0000-0002-7869-5311

Article ID: KVFD-2021-25357 Received: 02.01.2021 Accepted: 08.06.2021 Published Online: 12.06.2021

Abstract

The objective of this study is to assess the protective effect of chrysin (CH) against ovarian torsion-detorsion injury. Thirty-two female albino rats were divided into 4 groups as Control, Torsion/Detorsion (T/D), TD-CH, and CH. Ovarian torsion was done for 3 hours on TD and TD-CH groups and then detorsion was performed. 50 mg/kg of CH was administered to the TD-CH group via oral gavage half an hour before the detorsion. Subsequently, 50 mg/kg of CH was administered via oral gavage to TD-CH and CH groups for 14 days. At the end of the experiment, blood samples were collected and ovarian tissue were taken. SOD and GPx activities and GSH and 8-OHdG levels were studied in serum and ovarian tissue. Also, IL-18, KIM-1, NGAL, Cys-C levels were studied in serum samples. GSH levels and GPx, SOD activities in both serum and ovarian tissue were significantly lower in TD group compared to the control and TD-CH groups (P<0.05), whereas the 8-OHdG level was significantly higher (P<0.05). Treatment with CH resulted in a decrease in 8-OHdG level and an increase in GSH level, GPx and SOD activities in both serum and ovarian tissue in the TD-CH group compared to TD group (P<0.05). Chrysin could ameliorate ovarian injury. Essentially, this outcome is thanks to the antioxidant, anti-inflammatory, and antiapoptotic effects of chrysin. Furthermore, it also has significant effects on DNA oxidative damage.

Keywords: Ovary torsion, Chrysin, 8-OHdG, Antioxidant

Ovaryum Torsiyonu Uygulanmış Ratlarda Chrisinin Koruyucu Etkisi

Öz

Bu çalışmadaki amacımız ovaryum torsiyon detorsiyon hasarına karşı chrysinin (CH) koruyucu etkisini değerlendirmektir. Otuz iki adet dişi wistar albino rat 4 gruba ayrıldı. Grup 1. Kontrol grubu, grup 2: TD grubu; grup 3: TD-CH grubu; grup 4: CH grubu. TD ve TD- CH gruplarına 3 saat torsiyon uygulandı ve 3 saatin sonunda detorsiyon yapıldı. TD-CH grubuna detorsiyondan yarım saat önce 50 mg/kg CH oral gavaj ile verildi. Daha sonra TD-CH ve CH gruplarına 14 gün boyunca 50 mg/kg CH oral gavaj ile verildi. Deneme sonunda ratlar sakrifiye edilerek kan örnekleri ve ovaryum dokusu alındı. Serum ve ovaryum dokusunda SOD ve GPx aktiviteleri, GSH ve 8-OHdG seviyeleri, serum örneklerinde ise 8-OHdG, IL-18, KIM-1, NGAL, Cys-C seviyeleri çalışıldı. TD grubunda hem serum hem de ovaryum dokusunda, GSH seviyeleri, GPx ve SOD aktiviteleri kontrol ve TD-CH gruplarından anlamlı olarak düsükken (P<0.05), 8-OHdG seviyesi anlamlı olarak yüksekti (P<0.05), TD-CH grubunda, CH uygulaması TD grubu ile karşılaştırıldığında hem serum hem de ovaryum dokusunda 8-OHdG seviyesini anlamlı olarak düşürürken, GSH seviyesi, GPx ve SOD aktivitelerini anlamlı olarak arttırmıştır (P<0.05). Chrysin ovaryum hasarını düzeltebilir. Bu sonuç esas olarak chrysinin antioksidant, antiinflammatuvar ve antiapoptotik etkilerinden kaynaklanmaktadır. Dahası DNA hasarı üzerinde de önemli etkileri vardır.

Anahtar sözcükler: Ovaryum torsiyon, Chrysin, 8-OHdG, Antioksidant

INTRODUCTION

Ovarian torsion, which is defined as the twisting of the ovary and vascular stem around the axis of the suspensory

ligament, accounts for 3% of all gynecological emergencies^[1]. Albeit ovarian torsion occurs in all women and primarily in women of reproductive age ^[2]. Depending on the degree of torsion, venous return to the ovarian tissue decreases, and

How to cite this article?

Dirik D, Kömüroğlu AU, Koşal V, Başbuğan Y, Özdek U, Kolusarı P, Keleş ÖF: Protective effects of chrysin in rats with ovarian torsion. Kafkas Univ Vet Fak Derg, 27 (4): 417-424, 2021. DOI: 10.9775/kvfd.2021.25357

(*) Corresponding Author

Tel: +90 530 350 1819 E-mail: denizdirik@yyu.edu.tr (D. Dirik)



👝 🛈 🔄 This article is licensed under a Creative Commons Attribution-NonCommercial 4.0 International License (CC BY-NC 4.0)

subsequently, stromal edema and internal bleeding occur. If arterial blood flow stops, ischemic and necrotic processes begin in the tissue. Early diagnosis and management is indispensable to preserve ovarian function ^[3]. Due to non-specific symptoms such as vomiting, nausea, and pelvic pain, a delay is experienced in diagnosis almost always. Diagnostic difficulty in ovarian torsion leads to loss of ovarian tissue and function ^[4]. Ovarian torsion/detorsion (T/D) or ischemia/reperfusion (I/R) is a pathophysiological incident in which histological damage, which is associated with decreased perfusion following the lack of oxygen in the ovarian, occurs ^[5].

It releases reperfusion in the tissue following ischemia, and subsequent reactive oxygen species ^[4]. As a result of the reperfusion process, an excessive amount of molecular oxygen supplementation occurs in the ovary tissue. These reactive oxygen species (ROS) attack the cell membrane through the peroxidation of polyunsaturated fatty acids and lead to cellular damage ^[6].

Thus, oxidation has devastating effects on the ovarian tissue ^[5]. In healthy state, the ROS level is kept under control by antioxidants such as glutathione (GSH), glutathione peroxidase (GPx), and superoxide dismutase (SOD). However, in the event of oxidative stress, uncontrolled production of ROS damages biomolecules such as proteins, DNA, RNA and lipids, and cellular structure ^[7]. It has been revealed that I/R causes DNA strand breaks, oxidative DNA damage, and mutations ^[8]. 8-hydroxy-2' deoxyguanosine (8-OHdG) is a marker used to assess oxidative DNA damage and is a risk factor for various diseases ^[9].

Several antioxidants have been found to be effective in preventing oxidative damage and inflammation in ovarian tissue, which is exposed to I/R injury ^[10]. Chrysin is a natural flavonoid, found in honey, propolis, and various plant extracts. Antioxidant, anti-inflammatory, and antidiabetogenic effects of chrysin have been reported in numerous studies ^[11,12]. It has been also revealed that it has protective effects in testicular/IR injury ^[13].

Kidney injury molecule-1 (KIM-1), cystatin C (Cys-C), and Neutrophil gelatinase-associated lipocalin (NGAL) have emerged as a sensitive marker in the early diagnosis of glomerular damage ^[14]. KIM-1 is a type 1 transmembrane glycoprotein and is significantly upregulated from proximal tubular cells following renal stress such as ischemia or nephrotoxicity ^[15]. Neutrophil gelatinase-associated lipocalin (NGAL) is a stress protein released from damaged tubular cells following various damaging stimuli, and it is known as one of the promising biomarkers of acute kidney injury ^[16]. Cys-C is eliminated only by the kidneys, and early-stage renal lesions might lead to a change in serum Cyc-C level ^[14].

Interleukin-18 (IL-18) is the proinflammatory cytokine of the IL-1 superfamily and mediates the proinflammatory response and ischemic proximal tubular damage^[17]. Chrysin

alleviates renal impairment and morphological anomalies caused by ischemic reperfusion injury. Chrysin suppresses tubular apoptosis and inflammation in renal I/R injury ^[18].

Thus, to reveal these effects, we aimed in this study to investigate the effects of CH on oxidant and oxidant enzymes, in the event of ovarian T/D.

MATERIAL AND METHODS

Ethical Statement

This study was approved by the Van Yuzuncu Yil University Animal Experiments Local Ethics Committee (YUHAD-YEK, Date: 17/06.2020; Decision number: 2020/06-15).

Animal and Experimental Design

Thirty-two non-pregnant female Wistar albino rats, aged between 8 to 10 weeks, weighing between 150 and 200 g were used in the study. Animals were kept in polypropylene cages at 21°C with a 12-h light and 12-h dark cycle. Food and water were provided to the animals via *ad libitum* intake.

Rats were divided into 4 groups, with 8 rats in each group.

Control group (C group): No treatment was performed on the rats in this group.

Torsion/Detorsion (TD) group: Torsion was performed on ovaries of the rats in this group for 3 h, and subsequently, detorsion was performed.

Torsion/Detorsion-Chrysin (TD-CH) group: Torsion was performed on ovaries of the rats in this group for 3 h, and then 50 mg/kg of Chrysin was administered via oral gavage for 14 days^[2].

Chrysin (CH) group: 50 mg/kg of Chrysin was administered to this group via oral gavage for 14 days^[2].

The rats were sacrificed following the 14-day study.

Surgical Procedure

All surgical interventions were performed in a sterile setting and under appropriate laboratory conditions. Ketamine HCl (50 mg/kg) and xylazine HCl (10 mg/kg) were administered intraperitoneal for anesthesia. The abdomen was entered through a 2 cm longitudinal incision in the lower abdominal region of the rats. The vascular clip was applied approximately 1 cm above and below the left ovary, and reperfusion was achieved via relaparotomy 3 h later ^[19]. Half an hour before reperfusion, 50 mg/kg of chrysin was administered via oral gavage, and they were kept at 4°C for 15 min to coagulate. Subsequently, they were centrifuged at 3000 RPM for 15 min. Serums were stored at -20°C until the study day. The ovary was removed meticulously and stored at -20°C for biochemical assessment.

Collection of Samples

At the end of the study, in order to assess biochemical and pathological parameters, blood and ovary samples were taken 24 h after the administration of the last dose. Blood samples were taken into tubes without anticoagulant by cardiac route.

Biochemical Analysis

Following the surgical procedure, ovary tissue was removed and used for biochemical analysis. For biochemical analysis, ovary tissue was homogenized. The obtained supernatant and serum were stored at -20°C until they were studied. Ovary tissue SOD (Catalog No: SG-20188; Sinogeneclon Co., Hangzhou, China), GPx (Catalog No: SG-20976; Sinogeneclon Co., Hangzhou, China), 8-OHdG (Catalog No: YLA0061RA, YL Biotech Co. Ltd. Shamghai, China) and GSH (Catalog No: SG-20391; Sinogeneclon Co., Hangzhou, China), serum IL-18 (Catalog No: SG-20281, Sinogeneclon Co., Hangzhou, China), 8-OhdG (Catalog No: YLA0061RA, YL Biotech Co. Ltd. Shamghai, China), GSH (Catalog No: SG-20391; Sinogeneclon Co., Hangzhou, China), GPx (Catalog No: SG-20976; Sinogeneclon Co., Hangzhou, China), SOD (Catalog No: SG 20188; Sinogeneclon Co., Hangzhou, China), KIM-1 (Catalog No: SG 20751; Sinogenecton Co., Hangzhou, China), NGAL (Catalog No: SG-20801; Sinogeneclon Co., Hangzhou, China), Cys-c (Catalog No: SG-20197; Sinogeneclon Co., Hangzhou, China) levels were measured using ELISA kits via following the instructions of the manufacturer.

Histopathological Examination

Necropsy of rats was performed at the end of the trial. Ovarian tissue samples were taken and fixed in 10% buffered formaldehyde solution. The routine follow-ups of the tissues were performed. They were embedded in paraffin blocks and 4 μ m sections were taken with a microtome. The sections were stained with hematoxylineosin (H&E), examined under a light microscope (Nikon 80i-DS-RI2), and photographed.

Statistical Analysis

The software of SPSS 20.0 (SPSS for Windows Chicago, IL, USA) was used for statistical analysis. All data was presented

as mean and standard deviation. The Kolmogorov-Smirnov test was used to determine whether the data were normally distributed or not. One-way ANOVA was used for comparison of biochemical parameters between groups, and different groups were compared with post hoc Tukey's test. The results were considered statistically significant at P<0.05.

RESULTS

Ovarian tissue SOD and GPX activities and GSH and 8-OHdG levels are presented in *Table 1*. It was determined that in TD Group, whereas ovarian tissue GPx and SOD activity and GSH levels were significantly lower compared to TD-CH and the control group, the 8-OHdG level was significantly higher (P<0.05). Whereas the TD-CH group ovarian tissue GSH and 8-OHdG levels were significantly higher than the control group, SOD activity was found to be lower (P<0.05). The ovarian tissue GPx activity was similar in the control group and TD-CH groups (P>0.05).

It was found out that serum 8-OHdG and IL-18 levels of TD group were significantly higher compared to the control, TD-CH, and CH groups (P<0.05) (*Table 2*). Serum GSH level, GPx, and SOD activities were significantly lower in TD group compared to TD-CH, control, and CH groups (P<0.05). Serum KIM-1 level was determined to be significantly lower in CH group compared to the other groups (P<0.05). It was found out that serum NGAL level was significantly higher in TD group compared to C, TD-CH, and CH groups (P<0.05). It was determined that serum CYC-C level was significantly higher in TD and TD-CH groups compared to C and CH groups (P<0.05).

As a result of the examinations, a normal histological appearance was observed in the ovary tissues of the control group (*Fig. 1-A,B*). However, venous congestion and interstitial edema in the cortex of the ovary, capillary hyperemia in the secondary follicle, degenerative-necrotic changes in the luteal cells in the corpus luteum, and accumulation of hemosiderin pigment were detected in TD group (*Fig. 1-C,D,E*). Besides, a lesser venous congestion, degenerative and necrotic cells in the corpus luteum, and accumulation of hemosiderin pigment in macrophages were detected in ovarian tissues in D-CH group compared

Table 1. Ovary tissue SOD, GPx, activities and GSH and 8-OhdG levels					
Parameters	Grops				
	Control	TD	TD-CH	СН	
8-OHdG (ng/mL)	2.01±0.02°	2.5±0.07ª	2.31±0.05 ^b	1.73±0.9 ^d	
GPx (IU/mL)	27.28±1.4ª	24.83±1.1 ^b	28.39±0.8ª	27.17±0.1ª	
SOD (ng/mL)	204.54±12.3ª	150.54±6.5°	179.11±10.7 ^b	168.8±7.2 ^b	
GSH (ng/mL)	123.03±4.9 ^b	100.11±3.2 ^c	148.83±4.8ª	128.04±8.5 ^b	

^{*a,b,c,d*} Values within a row with different superscripts differ significantly at P<0.05; **TD:** Torsion/Detorsion; **TD-CH:** Torsion/Detorsion-Chrysin; **CH: Chrysin; GPx:** Glutathione peroxidase; **SOD:** superoxide dismutase:. **GSH:** Glutathione

Parameters	Grops				
	Control	TD	TD-CH	СН	
8-OHdG (ng/mL)	1.63±0.1 ^d	2.09±0.07ª	1.87±0.06 ^b	1.77±0.06°	
GPx (IU/mL)	29.25±1.4ª	18.93±1.2 ^d	21.52±0.8°	22.92±0.1 ^b	
SOD (ng/mL)	252.43±9.0ª	226.31±5.9 ^b	251.74±5.7ª	242.33±6.4 ^b	
GSH (ng/mL)	125.49±5.0 ^b	95.16±4.7°	135.87±8.3ª	119.10±4.1 ^b	
L-18 (pg/mL)	121.31±7.1 ^b	141.35±7.2ª	108.35±3.8 ^{b,c}	99.26±29.0℃	
KIM-1 (pg/mL)	87.36±3.0ª	87.65±2.5ª	88.53±3.6ª	86.20±5.22 ^b	
NGAL (ng/mL)	1.43±0.07 ^b	1.32±0.05°	1.52±0.05ª	1.51±0.07ª	
CYS-C (ng/mL)	16.15±1.1 ^b	18.87±0.4ª	18.85±0.4ª	13.95±0.6°	

^{a,b,c,d} Values within a row with different superscripts differ significantly at P<0.05; **TD:** Torsion/Detorsion; **DT-CH:** Torsion/Detorsion-Chrysin; **CH:** Chrysin; **GPx:** Glutathione peroxidase; **GSH:** Glutathione; **SOD:** superoxide dismutase; **IL-18:** interleukin-18; **KIM-1:** Kidney İnjure molecule; **NGAL:** Neutrophile gelatinase-associated lipocalin; **CYC-C:** Cystatin-C.

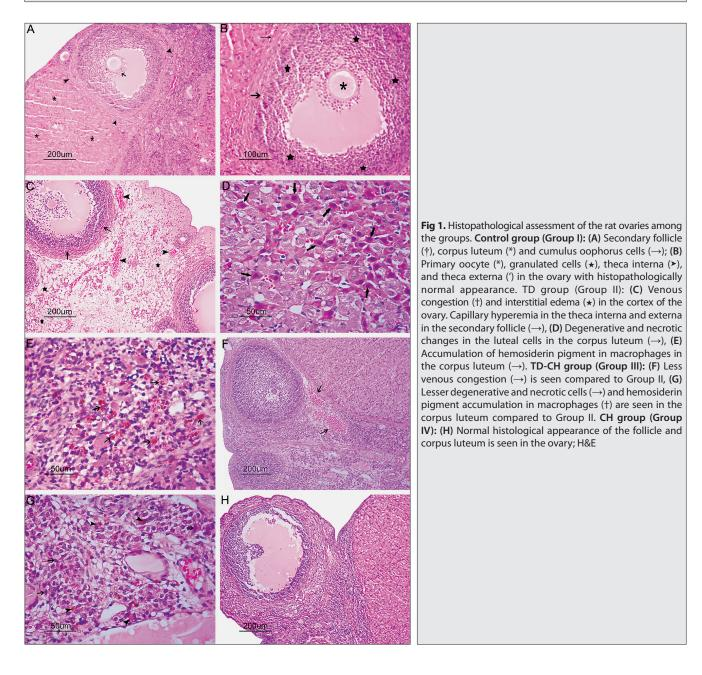

to TD group (*Fig. 1-F,G*). The normal histological appearance of the ovaries was observed in CH group similar to the control group (*Fig. 1-H*). As a result of all findings, it was concluded that the pathological findings significantly decreased in the ovaries of the rats which were administered with Chrysin by oral route following the torsion-detorsion procedure.

DISCUSSION

Ischemia-reperfusion injury is explained by the hypothesis that the accumulation of neutrophils and platelets occurs around the inflammation site due to activated complement and other inflammatory components. This accumulation of inflammatory cells increases the production of reactive oxygen species. Moreover, glycolysis, increased lactic acid concentration, and accumulation of intracellular Ca lower the intracellular pH and ends up with acidosis. This results in an increase in the intracytoplasmic lysosomal enzymes, which leads to injury in protein and cell membranes ^[4]. Antioxidant and oxidant balance is disturbed in the event of ischemia-reperfusion injury. Hence, it has been suggested that it might be beneficial to use antioxidant pharmacological agents during or before reperfusion to prevent I/R injury ^[20].

Ovarian detorsion without ovariectomy may preserve ovarian function, yet prophylactic measures against subsequent I/R injury are required. Thus, animal models have focused on antioxidant and anti-inflammatory pharmacological agents for protecting the ovary in the event of I/R injury^[2,21]. One of these agents is Chrysin (CH). The antioxidative property of Chrysin has been attributed to the inhibition of inducible nitric oxide synthase and cyclooxygenase-2 expression, and the inhibition of nuclear factor kappa B activity has been suggested to be CH antioxidative and anti-inflammatory^[22]. It has been demonstrated that CH protects rat ovaries from I/R injury through improving histopathological scores, increasing antioxidative activity, and decreasing lipid peroxidation^[2].

Glutathione is an abundant non-thiol protein that plays a key role in the coordination of antioxidant defense mechanisms. GSH acts as a substrate for several enzymes containing glutathione peroxidase and can capture reactive oxygen species directly. Decreased GSH level in tissue not only deteriorates cellular defense but also ends up with increased oxidative damage [23]. It has been revealed that Chrysin could increase GSH concentration by upregulating the gene transcription of glutamate-cysteine ligase (GCL), which catalyzes the rate-limiting step in glutathione synthesis, via ERK2/Nrf2 signaling [24]. In line with our study, Oral et al.^[25] demonstrated in their study that the GSH level of the ovary tissue decreased significantly in torsion group compared with the control groups. It has been revealed that the decrease in GSH level following detorsion in rats with ovarian torsion might be stemming

from the consumption during oxidative stress ^[26]. In the current study, while GSH level of ovarian tissue in TD group was determined to be significantly lower compared to the control group, CH administration caused an increase in GSH level.

The increase in GSH level and increase in SOD, CAT, and GPx activities indicate tissue healing after oxidative damage ^[27]. It has been revealed that 75 mg/kg/day CH administration protects against focal cerebral I/R injury effectively; also, SOD, GPx activities, and GSH levels significantly increased in the treatment group upon the administration of CH following the I/R injury ^[28]. It has been revealed that compared to I/R group a significant increase was detected in SOD activity in I/R-CH group, which were administered with a single dose of 50 mg/kg CH ^[2].

The antioxidant property of GSH has been attributed to its ability to increase antioxidant enzyme activities as well as its powerful feature of free radical capture ^[23,29]. In the current study, while GSH level of ovarian tissue in TD group was found to be significantly lower compared to the control group, CH administration caused an increase in GSH level.

Enzymatic antioxidants play a crucial role in protecting cells from oxidative damage ^[30]. SOD is the most significant enzyme that catalyzes superoxide radicals (O_2^{\cdot}) into molecular oxygen (O_2) and hydrogen peroxide (H_2O_2) . GPX is an enzyme that catalyzes H₂O₂ and lipid peroxides into water ^[30]. It has been shown in the ovarian torsion studies that SOD and GPX activities decreased in serum [5,31] and ovarian tissue [31]. In the current study, GPx and SOD activities in ovarian tissue and serum were determined to be significantly lower in TD group compared to C, CH, and TD-CH groups. CH administration caused decreasing SOD and GPx activities to increase. This mechanism of action is considered to stem from the hydroxyl groups in the 5th and 7th positions of the CH molecule, which directly eliminates free radicals [32]. It has also been determined that CH inhibits oxidative stress indirectly through regulating antioxidant enzyme activities [33]. It has been revealed in various studies that CH medication protects tissues against oxidative stress and induces an increase in antioxidant enzyme activities [13,34].

Reactive oxygen species cause deformation of DNAprotein bonds and changes in bases ^[35]. Biologically, I/R has been found to induce DNA strand breaks, oxidative DNA damage, and mutations ^[36,37]. 8-OHdG is one of the most stable DNA bases and is a well-established biomarker of oxidative damage in DNA ^[35]. 8-OHdG has been shown to be immunoreactive in ovarian I/R injury ^[8]. It has been revealed that ovarian tissue concentration of 8-OHdG significantly reduced in rats treated with 3-h torsion and 24-h detorsion compared to the control group ^[35]. Eken et al.^[38] revealed in their study that ovary 8-OHdG concentration increased significantly in T/D group compared to the control group. In the current study, serum and ovarian tissue 8-OHdG levels were determined to be significantly higher in TD group compared to TD-CH and CH groups. CH treatment significantly decreased both serum and ovarian 8-OHdG levels. CH antioxidant activity might reduce tissue damage, leading to a decrease in 8-OHdG level.

IL-18 is a pro-inflammatory cytokine and is also known as the interferon-gamma inducing factor. IL-18 is crucial in supporting host defense [39]. IL-18 is involved in the pathophysiology of various inflammatory diseases including I/R injury, transplant rejection, and autoimmune diseases ^[40]. It has been revealed that IL-18 whose expression is stimulated in cardiomyocytes by ROS could play a crucial role in myocardial I/R injury [41]. Administration of IL-18 binding proteins to human myocardiocytes improves cardiac function ^[42]. and has been shown to play a role in the cardiac inflammatory response to I/R injury in mice [40]. It was found out that IL-18 knockout mice with simulated kidney I/R injury were highly protected against I/R injury, and tubular damage was reduced [43]. CH displays various biological effects on the immune system. CH suppresses the inflammatory response and displays an antiinflammatory response [44]. Pro-inflammatory cytokines are modulators of host responses in trauma and immune response; hence, the anti-inflammatory response serves to reduce inflammation and promote healing while acting to exacerbate the disease [44]. CH with a double bond at C2-3 and a hydrogen group at R3 could inhibit pro-inflammatory cytokines [45]. In the current study, serum IL-18 level was found to be significantly higher in TD group compared to TD-CH, CH, and control groups. CH administration caused serum IL-18 level to decrease. The decrease in serum IL-18 level upon the CH administration might be due to the inhibition of CH proinflammatory cytokines.

Neutrophil Gelatinase-Associated Lipocalin (NGAL) induces epithelial protection and epithelial development following ischemia^[46]. It has been demonstrated that NGAL expression increases following renal ischemia [47]. NGAL is commonly found in numerous biological fluids and various cell types in humans. It serves to protect against bacterial infections in normal tissue and to modulate the oxidative system [48]. Kidney Injury Molecule-1 (KIM-1) has been suggested to play a significant role in removing damaged epithelial cells and dead cells via phagocytosis [46]. It has been revealed that ovarian tissue and serum NGAL levels in ovarian torsion are higher in T/D group compared to the control group, but this elevation is not significant ^[49]. It has been reported that the concentrations of KIM-1 and NGAL in urine are increased compared to the control group in the event of kidney I/R injury ^[50]. In the current study, serum KIM-1 level in TD group was akin to the control and TD-CH groups. Serum NGAL level was determined to be significantly higher in TD group compared to C, TD-CH, and CH groups. Serum Cyc-C level was found to be significantly higher in TD and TD-CH groups compared to C and CH groups. It has been revealed that NGAL uses the BCL2/BAX signaling pathway in renal tubular epithelial cell apoptosis ^[51]. It has been demonstrated that NGAL is reduced in apoptotic tubular cells, and this renoprotective effect is thanks to the inhibition effect of caspase-3 activation ^[52]. Thus, the fact that the serum NGAL level in the presented study was significantly lower in TD group compared to the other groups may be due to ovarian torsion increasing apoptosis in the kidney, and it can be stated that CH in TD-CH group has a protective effect on the kidney, since the serum NGAL level is significantly higher than TD group.

In TD group, venous congestion and interstitial edema in the ovarium cortex, capillary hyperemia in the secondary follicle, and degenerative necrotic cells in luteal cells in the corpus luteum were detected when we evaluated the histopathologic findings and compared them with the control group. In the TD-CH group, lesser venous congestion, lesser degenerative and necrotic cells in the corpus luteum were detected in ovarium tissues compared to TD group. Turkoz et al.^[26] found that vascular congestion, hemorrhage, and edema in the ovarium tissue increased in the torsion detorsion group compared to the control group. When the I/R process occurs, inflammatory cells cause an increase in free oxygen radicals that lead to tissue damage by the mechanism of inflammation [53]. Compression of ovarian vessels due to stromal edema and ovarian enlargement prevents lymphatic and venous outflow first and subsequently arterial inflow. Ovarian arterial pressure is then blocked due to stromal pressure, resulting in infarction and necrosis in addition to microscopic bleeding in the ovarian tissue ^[21]. Consistent with our study, Hortu et al.^[19] revealed a higher incidence of histopathological scars such as vascular congestion and hemorrhage and increased cellular damage in the torsion group compared to the control group. It has been demonstrated that Chrysin improves histological changes such as vascular congestion, hemorrhage, edema, and inflammatory cell infiltration in ovarian tissue, which underwent ovarian torsion ^[2]. In the current study, chrysin treatment significantly reduced the pathological findings in the ovaries. Anti-inflammatory and antioxidant properties of Chrysin could prevent the effects of I/R injury

In conclusion, it is considered in this study that CH administration could be effective in reducing ovarian injury during the TD procedure. The antioxidant and antiinflammatory properties of CH could protect the ovary and lower injury during torsion-detorsion. Furthermore, CH has considerable effects on oxidative DNA damage.

FINANCIAL SUPPORT

None.

CONFLICT OF INTEREST

The authors declared that there is no conflict of interest.

AUTHOR CONTRIBUTIONS

DD, AUK, UO, VK, YB, PK and OFK experimental Study, AUK and UO laboratory study, OFK pathological examination, AUK statistic, DD, AUK, UO, VK, YB, PK and OFK literature search and article writing.

REFERENCES

1. Huchon C, Fauconnier A: Adnexal torsion: A literature review. *Eur J Obstet Gynecol Reprod Biol*, 150 (1): 8-12, 2010. DOI: 10.1016/j. ejogrb.2010.02.006

2. Melekoglu R, Ciftci O, Eraslan S, Alan S, Basak N: The protective effects of glycyrrhetinic acid and chrysin against ischemia-reperfusion Injury in rat ovaries. *Biomed Res Int*, 2018:5421308, 2018. DOI: 10.1155/2018/5421308

3. Harkins G: Ovarian torsion treated with untwisting: Second look 36 hours after untwisting. *J Minim Invasive Gynecol*, 14 (3): 270, 2007. DOI: 10.1016/j.jmig.2006.10.006

4. Karakaş S, Kaya C, Güraslan H, Sakiz D, Süzen Çaypinar S, Cengiz H, Ekin M, Yaşar L: Effect of metformin and detorsion treatment on serum anti-Müllerian hormonelevels and ovarian histopathology in a rat ovarian torsion model. *Turk J Med Sci*, 50 (2): 455-463, 2020. DOI: 10.3906/sag-1803-196

5. Soltani M, Moghimian M, Abtahi H, Shokoohi M: The protective effect of Matricaria chamomilla extract on histological damage and oxidative stress induced by Torsion/Detorsion in adult rat ovary. *IJWHRS*, 5 (3): 187-192, 2017. DOI: 10.15296/ijwhr.2017.34

6. Li C, Jackson RM: Reactive species mechanisms of cellular hypoxiareoxygenation injury. *Am J Physiol Cell Physiol*, 282 (2): C227-C241, 2002. DOI: 10.1152/ajpcell.00112.2001

7. Ugurel V, Cicek AC, Cemek M, Demirtas S, Kocaman AT, Karaca T: Antioxidant and antiapoptotic effects of erdosteine in a rat model of ovarian ischemia-reperfusion injury. *Iran J Basic Med Sci*, 20 (1): 53-58, 2017. DOI: 10.22038/ijbms.2017.8093

8. Geyikoglu F, Koc K, Erol HS, Colak S, Ayer H, Jama S, Eser G, Dortbudak MB, Saglam YS: The propolis and boric acid can be highly suitable, alone/or as a combinatory approach on ovary ischemia-reperfusion injury. *Arch Gynecol Obstet*, 300 (5): 1405-1412, 2019. DOI: 10.1007/s00404-019-05303-9

9. Varodi C, Pogacean F, Coros M, Rosu MC, Stefan-van Staden RI, Gal E, Tudoran LB, Pruneanu S, Mirel S: Detection of 8-Hydroxy-2'-Deoxyguanosine Biomarker with a Screen-Printed Electrode Modified with Graphene. *Sensors*, 19:4297, 2019. DOI: 10.3390/s19194297

10. Prieto-Moure B, Lloris-Carsí JM, Barrios-Pitarque C, Toledo-Pereyra L-H, Lajara-Romance JM, Berda-Antolí M, Lloris-Cejalvo J, Cejalvo-Lapeña D: Pharmacology of ischemia-reperfusion. translational research considerations. *J Invest Surg*, 29 (4): 234-249, 2016. DOI: 10.3109/ 08941939.2015.1119219

11. Khan R, Khan AQ, Qamar W, Lateef A, Tahir M, Rehman MU, Ali F, Sultana S: Chrysin protects against cisplatin-induced colon. toxicity via amelioration of oxidative stress and apoptosis: probable role of p38MAPK and p53. *Toxicol Appl Pharmacol*, 258 (3): 315-329, 2012. DOI: 10.1016/j. taap.2011.11.013

12. Belhan S, Özkaraca M, Özdek U, Kömüroğlu AU: Protective role of chrysin on doxorubicin-induced oxidative stress and DNA damage in rat testes. *Andrologia*, 52 (9): e13747, 2020. DOI: 10.1111/and.13747

13. Belhan S, Yıldırım S, Karasu A, Kömüroğlu AU, Özdek U: Investigation of the protective role of chrysin within the framework of oxidative and inflammatory markers in experimental testicular ischaemia/reperfusion injury in rats. *Andrologia*, 52 (9): e13714, 2020. DOI: 10.1111/and.13714

14. Lei L, Li LP, Zeng Z, Mu JX, Yang X, Zhou C, Wang ZL, Zhang H: Value of urinary KIM-1 and NGAL combined with serum Cys C for predicting acute kidney injury secondary to decompensated cirrhosis. *Sci Rep*, 8 (1): 7962, 2018. DOI: 10.1038/s41598-018-26226-6

423

15. Westhoff JH, Seibert FS, Waldherr S, Bauer F, Tönshoff B, Fichtner A, Westhoff TH: Urinary calprotectin, kidney injury molecule-1, and neutrophil gelatinase-associated lipocalin for the prediction of adverse outcome in pediatric acute kidney injury. *Eur J Pediatr*, 176 (6): 745-755, 2017. DOI: 10.1007/s00431-017-2907-y

16. Bolignano D, Coppolino G, Lacquaniti A, Buemi M: From kidney to cardiovascular diseases: NGAL as a biomarker beyond the confines of nephrology. *Eur J Clin Invest*, 40 (3): 273-276, 2010. DOI: 10.1111/j.1365-2362.2010.02258.x

17. Liu Y, Guo W, Zhang J, Xu C, Yu S, Mao Z, Wu J, Ye C, Mei C, Dai B: Urinary interleukin 18 for detection of acute kidney injury: A metaanalysis. *Am J Kidney Dis*, 62 (6): 1058-1067, 2013. DOI: 10.1053/j.ajkd. 2013.05.014

18. Xu M, Shi H, Liu D: Chrysin protects against renal ischemia reperfusion induced tubular cell apoptosis and inflammation in mice. *Exp Ther Med*, 17 (3): 2256-2262, 2019. DOI: 10.3892/etm.2019.7189

19. Hortu I, Ilgen O, Sahin C, Akdemir A, Yigitturk G, Erbas O: Losartan ameliorates ovarian ischaemia/reperfusion injury in rats: an experimental study. *J Obstet Gynaecol*, 40 (8): 1148-1154, 2020. DOI: 10.1080/01443615.2019.1701639

20. Kılıç A, Uyanıkoğlu H, İncebiyik A: Protective effect of N-acetylcystein and resveratrol on ischemia-reperfusion injury in rat ovary. *Dicle Med J*, 43 (2): 229-236, 2016.

21. Kurt RK, Dogan AC, Dogan M, Albayrak A, Kurt SN, Eren F, Okyay AG, Karateke A, Duru M, Fadillioglu E: Protective effect of colchicine on ovarian ischemia–reperfusion injury: an experimental study. *Reprod Sci*, 22 (5): 545-550, 2015. DOI: 10.1177/1933719114553065

22. Ha SK, Moon E, Kim SY: Chrysin suppresses LPS-stimulated proinflammatory responses by blocking NF-κB and JNK activations in microglia cells. *Neurosci Lett*, 485 (3): 143-147, 2010. DOI: 10.1016/j.neulet. 2010.08.064

23. Pushpavalli G, Kalaiarasi P, Veeramani C, Pugalendi KV: Effect of chrysin on hepatoprotective and antioxidant status in D-galactosamine-induced hepatitis in rats. *Eur J Pharmacol*, 631 (1-3): 36-41, 2010. DOI: 10.1016/j.ejphar.2009.12.031

24. Huang CS, Lii CK, Lin AH, Yeh YW, Yao HT, Li CC, Wang TS, Chen HW: Protection by chrysin, apigenin, and luteolin against oxidative stress is mediated by the Nrf2-dependent up-regulation of heme oxygenase 1 and glutamate cysteine ligase in rat primary hepatocytes. *Arch Toxicol*, 87 (1): 167-178, 2013. DOI: 10.1007/s00204-012-0913-4

25. Oral A, Odabasoglu F, Halici Z, Keles ON, Unal B, Coskun AK, Kilic C, Surer I, Salman AB: Protective effects of montelukast on ischemiareperfusion injury in rat ovaries subjected to torsion and detorsion: biochemical and histopathologic evaluation. *Fertil Steril*, 95 (4): 1360-1366, 2011. DOI: 10.1016/j.fertnstert.2010.08.017

26. Turkoz Y, Celik O, Hascalik S, Cigremis Y, Hascalik M, Mizrak B, Yologlu S: Melatonin reduces torsion-detorsion injury in rat ovary: biochemical and histopathologic evaluation. *J Pineal Res*, 37 (2): 137-141, 2004. DOI: 10.1111/j.1600-079X.2004.00146.x

27. Carden DL, Granger DN: Pathophysiology of ischaemia–reperfusion injury. *J Pathol,* 190 (3): 255-266, 2000. DOI: 10.1002/(SICI)1096-9896 (200002)190:3<255::AID-PATH526>3.0.CO;2-6

28. Yao Y, Chen L, Xiao J, Wang C, Jiang W, Zhang R, Hao J: Chrysin protects against focal cerebral ischemia/reperfusion injury in mice through attenuation of oxidative stress and inflammation. *Int J Mol Sci*, 15 (11): 20913-20926, 2014. DOI: 10.3390/ijms151120913

29. Pietta PG: Flavonoids as antioxidants. *J Nat Prod*, 63 (7): 1035-1042, 2000. DOI: 10.1021/np9904509

30. Kandemir FM, Kucukler S, Eldutar E, Caglayan C, Gülçin İ: Chrysin protects rat kidney from paracetamol-induced oxidative stress, Inflammation, apoptosis, and autophagy: a multi-biomarker approach. *Sci Pharm*, 85:4, 2017. DOI: 10.3390/scipharm85010004

31. Erdem AO, Ozkisacik S, Coskun OD, Dogan S, Culhaci N, Yazici M: The long-term protective effect of hypothermia and gradual detorsion on ovarian tissue in adnexal torsion/detorsion model in rats. *J Pediatr Surg*, 55 (8): 1639-1644, 2020. DOI: 10.1016/j.jpedsurg.2019.10.022 **32.** Mantawy EM, El-Bakly WM, Esmat A, Badr AM, El-Demerdash E: Chrysin alleviates acute doxorubicin cardiotoxicity in rats via suppression of oxidative stress, inflammation and apoptosis. *Eur J Pharmacol*, 728, 107-118, 2014. DOI: 10.1016/j.ejphar.2014.01.065

33. Rehman MU, Tahir M, Khan AQ, Khan R, Lateef A, Oday OH, Qamar W, Ali F, Sultana S: Chrysin suppresses renal carcinogenesis via amelioration of hyperproliferation, oxidative stress and inflammation: plausible role of NF-κB. *Toxicol Lett*, 216 (2-3): 146-158, 2013. DOI: 10.1016/j.toxlet.2012.11.013

34. Pushpavalli G, Veeramani C, Pugalendi KV: Influence of chrysin on hepatic marker enzymes and lipid profile against D-galactosamineinduced hepatotoxicity rats. *Food Chem Toxicol*, 48 (6): 1654-1659, 2010. DOI: 10.1016/j.fct.2010.03.040

35. Sahin Ersoy G, Eken M, Tal R, Oztekin D, Devranoglu B, Isik Kaygusuz E, Cevik O: N-acetylcysteine leads to greater ovarian protection than enoxaparin sodium in a rat ovarian torsion model. *Reprod Biomed Online*, 33 (1): 93-101, 2016. DOI: 10.1016/j.rbmo.2016.03.009

36. Pressly JD, Park F: DNA repair in ischemic acute kidney injury. *Am J Physiol Renal Physiol*, 312 (4): F551-F555, 2017. DOI: 10.1152/ ajprenal.00492.2016

37. Demiryilmaz I, Turan MI, Kisaoglu A, Gulapoglu M, Yilmaz I, Suleyman H: Protective effect of nimesulide against hepatic ischemia/ reperfusion injury in rats: effects on oxidant/antioxidants, DNA mutation and COX-1/COX-2 levels. *Pharmacol Rep,* 66 (4): 647-652, 2014. DOI: 10.1016/j.pharep.2014.02.015

38. Eken MK, Ersoy GS, Kaygusuz El, Devranoğlu B, Takır M, Çilingir Ö T, Çevik Ö: Etanercept protects ovarian reserve against ischemia/ reperfusion injury in a rat model. *Arch Med Sci*, 15 (4): 1104-1112, 2019. DOI: 10.5114/aoms.2017.72406

39. Roy U: Insight into the structures of Interleukin-18 systems. *Comput Biol Chem*, 88:107353, 2020. DOI: 10.1016/j.compbiolchem.2020.107353

40. Gu H, Xie M, Xu L, Zheng X, Yang Y, Lv X: The protective role of interleukin-18 binding protein in a murine model of cardiac ischemia/ reperfusion injury. *Transpl Int,* 28 (12): 1436-1444, 2015. DOI: 10.1111/ tri.12683

41. Venkatachalam K, Prabhu SD, Reddy VS, Boylston WH, Valente AJ, Chandrasekar B: Neutralization of interleukin-18 ameliorates ischemia/ reperfusion-induced myocardial injury. *J Biol Chem*, 284 (12): 7853-7865, 2009. DOI: 10.1074/jbc.M808824200

42. Pomerantz BJ, Reznikov LL, Harken AH, Dinarello CA: Inhibition of caspase 1 reduces human myocardial ischemic dysfunction via inhibition of IL-18 and IL-1β. *Proc Natl Acad Sci U S A*, 98 (5): 2871-2876, 2001. DOI: 10.1073/pnas.041611398

43. Wu H, Craft ML, Wang P, Wyburn KR, Chen G, Ma J, Hambly B,

Chadban SJ: IL-18 contributes to renal damage after ischemia-reperfusion. *JAm Soc Nephrol*, 19 (12): 2331-2341, 2008. DOI: 10.1681/ASN.2008020170

44. Zeinali M, Rezaee SA, Hosseinzadeh H: An overview on immunoregulatory and anti-inflammatory properties of chrysin and flavonoids substances. *Biomed Pharmacother*, 92, 998-1009, 2017. DOI: 10.1016/j.biopha.2017.06.003

45. Hougee S, Sanders A, Faber J, Graus YM, van den Berg WB, Garssen J, Smit HF, Hoijer MA: Decreased pro-inflammatory cytokine production by LPS-stimulated PBMC upon in vitro incubation with the flavonoids apigenin, luteolin or chrysin, due to selective elimination of monocytes/macrophages. *Biochemical Pharmacol*, 69 (2): 241-248, 2005. DOI: 10.1016/j.bcp.2004.10.002

46. Andreucci M, Faga T, Pisani A, Perticone M, Michael A: The ischemic/ nephrotoxic acute kidney injury and the use of renal biomarkers in clinical practice. *Eur J Intern Med*, 39, 1-8, 2017. DOI: 10.1016/j.ejim.2016.12.001

47. Zhao C, Ozaeta P, Fishpaugh J, Rupprecht K, Workman R, Grenier F, Ramsay C: Structural characterization of glycoprotein NGAL, an early predictive biomarker for acute kidney injury. *Carbohydr Res*, 345 (15): 2252-2261, 2010. DOI: 10.1016/j.carres.2010.07.024

48. Bauvois B, Pramil E, Jondreville L, Chapiro E, Quiney C, Maloum K, Susin SA, Nguyen-Khac F: Relation of neutrophil gelatinase-associated lipocalin overexpression to the resistance to apoptosis of tumor B Cells in chronic lymphocytic leukemia. *Cancers*, 12 (8): 2124, 2020. DOI: 10.3390/ cancers12082124

49. Güleç Başer B, İslimye Taşkın M, Adalı E, Öztürk E, Hısmıoğulları AA, Yay A: Does progesterone have protective effects on ovarian ischemia-reperfusion injury? *J Turk Ger Gynecol Assoc*, 19 (2): 87-93, 2018. DOI: 10.4274/jtgga.2017.0047

50. Impellizzeri D, Bruschetta G, Ahmad A, Crupi R, Siracusa R, Di Paola R, Paterniti I, Prosdocimi M, Esposito E, Cuzzocrea S: Effects of palmitoylethanolamide and silymarin combination treatment in an animal model of kidney ischemia and reperfusion. *Eur J Pharmacol*, 762, 136-149, 2015. DOI: 10.1016/j.ejphar.2015.05.010

51. Gong L, Yu H, ZhuGe Y, Yu Q: Neutrophil gelatinase-associated lipocalin protects renal tubular epithelial cell in ischemic/reperfusion injury rats via apoptosis-regulating proteins. *Ren Fail*, 34 (6): 777-783, 2012. DOI: 10.3109/0886022x.2012.678173

52. Zang XJ, An SX, Feng Z, Xia YP, Song Y, Yu Q: In vivo mechanism study of NGAL in rat renal ischemia-reperfusion injury. *Genet Mol Res*, 13 (4): 8740-8748, 2014. DOI: 10.4238/2014.October.27.15

53. Liou KT, Shen YC, Chen CF, Tsao CM, Tsai SK: Honokiol protects rat brain from focal cerebral ischemia-reperfusion injury by inhibiting neutrophil infiltration and reactive oxygen species production. *Brain Res,* 992 (2): 159-166, 2003. DOI: 10.1016/j.brainres.2003.08.026